

# THIS IS UNUSUAL DECAY



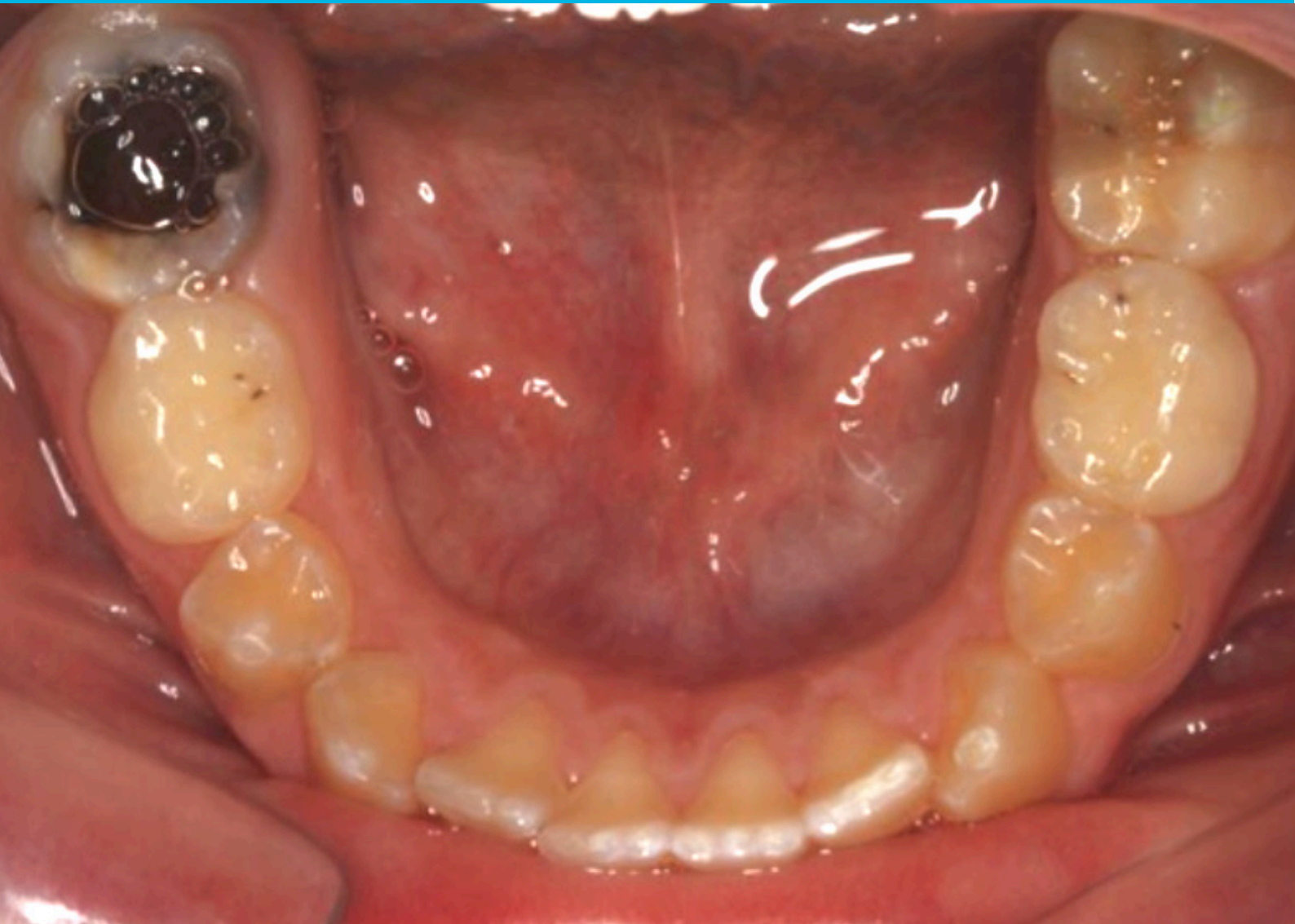

## IS THIS NORMAL CARIES OR INSTEAD MOLAR HYPOMIN THAT HAS PROGRESSED TO DECAY?

**Is it unusual that one adult molar (46) has advanced decay?**

- *does the contralateral molar show obvious signs of decay?*
- *do the primary molars suggest a history of severe caries?*
- *is the oral hygiene and gingival status indicative of normal caries?*