

# THIS IS DENTAL FLUOROSIS



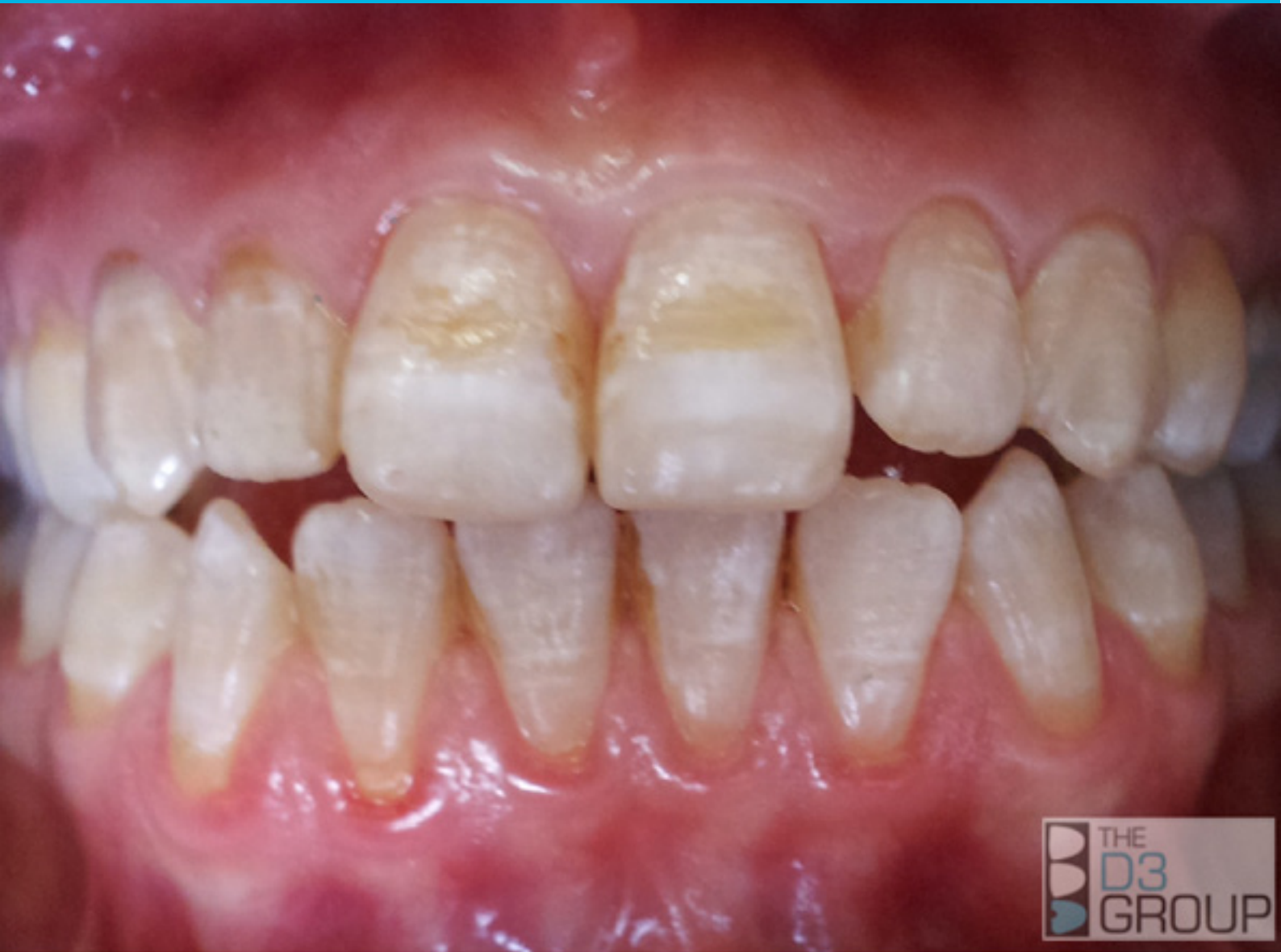

## MODERATE DENTAL FLUOROSIS

- *diffuse opacities*
- *symmetrical both arches*