

THIS IS AMELOGENESIS IMPERFECTA (AI)



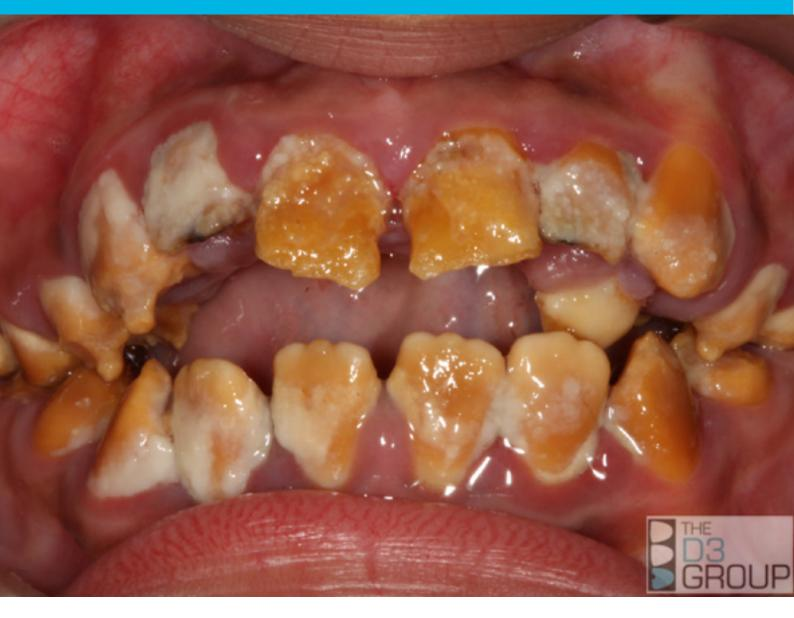

SEVERE HYPOCALCIFIED TYPE

- all teeth abnormal in both arches
- discoloured enamel, extensive loss in uppers





© The D3 Group' and 'The Chalky Teeth Campaign' are copyrights of The D3 Group. All rights reserved.